Consistent with Arsenical Keratosis

Pearls



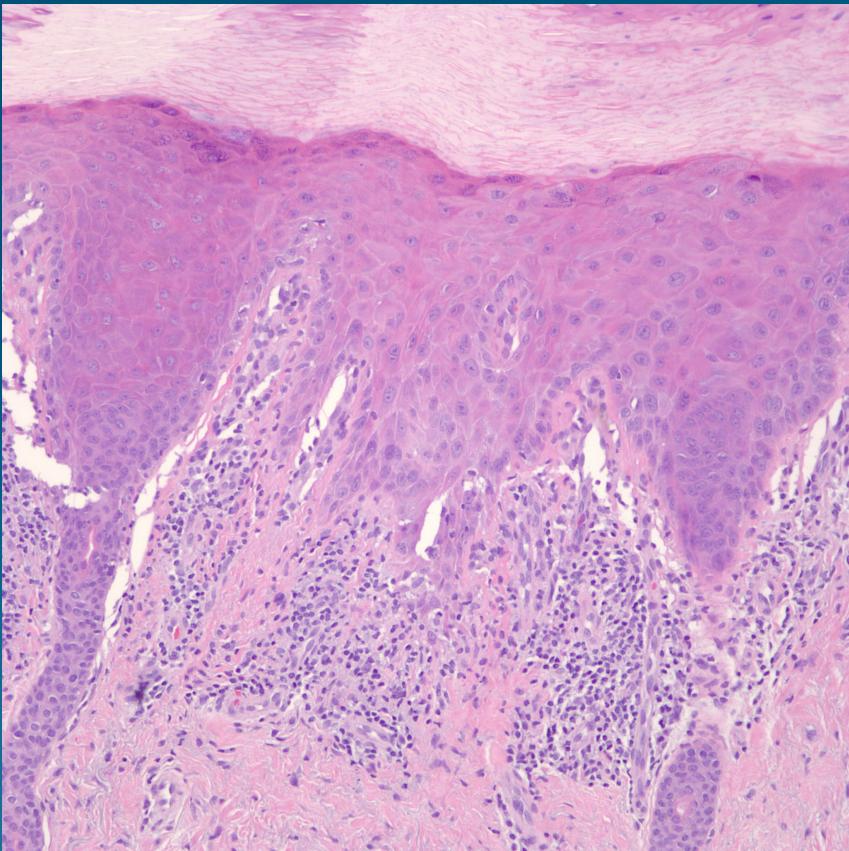

- Variable histopathology, clinical-pathology correlation with arsenic exposure
- Vary from seborrheic keratosis-like lesions to hyperplastic actinic keratosis to Bowen's disease